

Egyptian Journal of Medical Research (EJMR)



### Expression Of TIM-3 And CEACAM-1 In Bladder Urothelial Carcinoma (Immunohistochmical And Histopathological Study)

Abla Sayed Mahmoud<sup>a</sup>, Sahar Ali Daoud<sup>a</sup>, Wesam Ismail Moustafa<sup>a</sup>, Osama Sayed<sup>b</sup>, Badawia Bayoumi Ibrahim<sup>c</sup> Marwa Mohamed Sayed<sup>a</sup> Sarah Abdelrahman Mohammed<sup>a</sup>

<sup>a</sup> Pathology department, Faculty of medicine, Beni- Suef University, Beni- Suef, Egypt

<sup>b</sup> Urology department, Faculty of medicine, Beni- Suef University, Beni-Suef, Egypt

<sup>c</sup> Pathology department, Faculty of medicine, Cairo University, Cairo, Egypt

#### Abstract:

Background and objectives: Urothelial carcinoma is now considered to be the most important tumor of the urinary bladder in Egypt especially after decreased prevalence of schistosomiasis. Due to few available therapeutic approaches and partial success in improving patients' survival, novel immunotherapeutic agents such as immune checkpoint inhibitors become a promising hope especially after PD-1 and CTLA-4 being clinically relevant. TIM-3 which is another immune checkpoints molecule is recently appeared to be associated with immune suppression in many tumors and has been reported to be aberrantly expressed in several human malignancies including urothelial carcinoma. One of the TIM-3 discovered ligands is CEACAM-1. The latter has been linked to malignancy progression and metastatic spread and has been expressed in many tumor types. The aim of our work is to evaluate the expression of TIM-3 and CEACAM-1 in bladder urothelial carcinoma and analyse their correlations with clinical and pathological related factors. **Methods:** Different TIM-3 and CEACACM-1 expressions were evaluated in immunohistochemically stained paraffin embedded sections from 60 Egyptian patients with bladder urothelial carcinoma. Expression was correlated with the available clinical and pathological data. **Results:** Both TIM-3 and CEACAM-1 were expressed in cancer cells, tumor infiltrating lymphocytes and endothelial cells. TIM-3 expression by cancer cells showed significant correlation with tumor necrosis and TIM-3 expression by TILs. TIM-3 expression by TILs significantly related to TIM-3 expression by endothelial cells. Endothelial CEACAM-1 positivity significantly correlated to tumor grade, associated inflammation, tumor necrosis, muscle invasion and tumor

differentiation. CEACAM-1 expression by TILs was significantly related to its expression in tumor cells and absent vascular emboli. Regarding correlations between the both studied markers, expression of TIM-3 by cancer cells was significantly correlated to CEACAM-1 expression by both TILs and endothelial cells. In addition, TIM-3 and CEACAM-1 expressions by TILs were significantly positively correlated. **Conclusion:** The expressions of TIM-3 and CEACAM-1 in urothelial cancer cells and TILs suggest a potential role for these molecules in cancer development and progression and introduce them as a novel targets in bladder cancer therapy. In addition, endothelial CEACAM-1 expression could be a marker of tumor progression and invasiveness. **Keywords:** TIM-3, CEACAM-1, urothelial carcinoma, immunotherapy.

#### **1. Introduction:**

Urothelial carcinoma (UC) of the urinary tract is one of the top ten most common types of malignancy worldwide and the urinary bladder is the most common pathologic site of occurrence (1). In Egypt, bladder cancer is a big health burden where it is one of the commonest cancers (2). UC is well recognized as an immunogenic and immunoresponsive tumor and the intravesicle bacillus calmette-Guerin (BCG) therapeutic strategy is a well-defined proof of that (3).

The expression of immune checkpoint proteins is considered one of the tumor mechanisms to evade immune surveillance and promote immune tolerance. In recent years, several different monoclonal antibodies directing these checkpoints have been approved the by Food and Drug Administration (FDA) for UC (4).

A number of novel immune checkpoints targets currently are under investigation like T-cell immunoglobulin mucin-3 (TIM-3) that may soon emerge as important treatment options for patients with UC. TIM-3 is considered an activation-induced inhibitory molecule that is found to be expressed on activated human T cells, NK cells, and monocytes. It has a role in immune tolerance and revealed to induce T-cell exhaustion in chronic viral infection and cancers (5).

In bladder UC, TIM-3 has appeared to have an important role in its aggressive growth by antagonizing anti-tumor immunity and inducing tumor progression at several levels. These findings have suggested that TIM-3 expression could be a poor prognostic variable for patient survival and introducing it as a potential biomarker intended for UC therapies development (6).

Carcinoembryonic antigen cell adhesion molecule 1 (CEACAM-1) has been emerged as a heterophilic TIM-3 ligand required to mediate T-cell inhibition and this interaction has been found to be crucial in autoimmunity and anti-tumor immunity control (7). In addition, a decade ago, CEACAM-1 has been reported as a novel urinary marker for bladder cancer with urinary levels increasing with advancing stage and grade (8).

The co-expression of TIM-3 and CEACAM-1 in colorectal cancer has been studied and the results suggest that both can mediate T cell exhaustion and can be potential biomarkers for colorectal cancer prediction (9). Furthermore, all anti-TIM-3 antibodies that have proved functional efficacy in mouse cancer models have been found to interfere with CEACAM-1 binding. Thus, the TIM-3–CEACAM-1 axis has the potential to be an important target for immunotherapy for cancer (10).

#### 2. Materials and Methods:

The material of this study consisted of 60 urothelial carcinoma specimens; 37 obtained by trans-urethral resection and 23 by radical cystectomies, collected retrospectively and prospectively from the pathology lab of Beni-Suef university hospital in the form of formalin fixed paraffin embedded tissue blocks. Demographic and pathological data were obtained from patients' reports.

Inclusion criteria were primary bladder urothelial carcinoma treated either with radical cystectomy or transuretheral resection, adequate viable tumor tissue, available clinical data. Exclusion criteria included secondary urothelial carcinoma or bladder squamous cell carcinoma.

#### Histopathologic study

The H&E sections were re-evaluated for the tumor type and its grade according to the WHO 2016 histological classification of tumors of the urinary tract (**11**). The depth of tumor invasion in *56 cases only (as 4 cases were without submitted muscle)*, associated bilharziasis, presence of tumor necrosis, degree of associated inflammatory response and perineural and vascular invasion were also re-evaluated. In the 23 radical cystectomy specimens, tumors were staged according to the 8<sup>th</sup> edition of Tumor Node Metastasis TNM system of the American Joint Committee on Cancer (AJCC) (**12**) and the lymph node status were mentioned as negative or positive.

#### Immunohistochemical (IHC) study:

Immunohistochemical studies were performed on five-micron sections prepared from formalin-fixed and paraffin embedded tissue using standard autostaining protocols on Ventana Benchmark XT autostainer a (Ventana Medical Systems, Inc. Tucson, AZ). Deparaffinization and antigen retrieval (i-view detection system; Ventana) were carried out as automated program of the Ventana an autostainer. The primary antibodies were polyclonal TIM3 antibody (Catalogue No.:abx225210, Abbexa, Cambridge, UK) and polyclonal CEACAM1 antibody (Catalogue No.:abx104701, Abbexa, Cambridge, UK).

In each staining session for each TIM3 antibody and CEACAM-1 antibody, a section from the tonsil previously known to be positive for both of each was used as a positive control. As a negative control, a tissue section was processed in the above mentioned sequence, but the primary antibody was not added and instead PBS was used in this step.

#### Slides examination and imaging:

All slides were examined by both light microscopy and by the virtual microscopy (Leica, APERIO LV1) in the pathology lab of Beni-Suef university hospital. All included photos were imaged by the virtual microscope.

#### Interpretation of TIM3 immunostaining

The tissue tumor sections were examined for the expression of TIM-3 in tumor cells, TILs and endothelial cells. For tumor cells evaluation, five visual fields were randomly selected in each section, and 200 tumor cells were counted in each visual field at x200 magnification. Cells were regarded as positive if the cell membrane and/or cytoplasm stained brown. The percentage of positive cells and the intensity of staining were evaluated in all sections, and the final score for each section was derived from the multiplication of the two.

The scoring system for the percentage of positive cells was as follows: 1 point:  $\leq 33\%$ ; 2 points:  $\geq 33$  to  $\leq 66\%$ ; 3 points:  $\geq 66\%$ . The scoring system for staining intensity was as follows: 1 point: absent/weak staining; 2 points: moderate staining; 3 points: strong staining. Sections with a final overall score of  $\leq 3$  were classified as the TIM-3 low expression group; other sections were classified as the TIM-3 high expression group (13).

TILs were examined in all sections for TIM-3 expression, and were graded as low expression if <20% of cell were positive, high expression if  $\geq20\%$  and negative if <1% (14). TIM-3 expression by endothelial cells was considered as positive or negative.

### Interpretation of CEACAM1 immunostaining

The tumour tissue sections were examined for the expression of CEACAM1 in tumor cells, TILs and endothelial cells. For tumor cells evaluation; cells were regarded as positive if the cell membrane and/or cytoplasm stained brown. A proportion and an intensity scores were assigned to each specimen.

The proportion score represented the estimated proportion of positive tumor cells (0: none; 1: <10%; 2: 10-33%; 3: >33-66% and 4: >66%). The intensity score represented the average intensity of the positive tumor cells (0: none; 1: weak; 2: intermediate; 3: strong). The proportion and intensity scores were then added to obtain a total score, which ranged from 0 to 7. All specimens were divided into 3 groups for further statistical analyses (negative/ weak expression: 0–2 points;

moderate expression: 3–4 points; strong expression: 5-7 points) (15).

TILs and endothelial cells were examined in all sections for CEACAM-1 expression, and were graded as done for TIM-3.

#### Statistical analysis

Data were statistically described in terms of mean  $\pm$  standard deviation range, frequencies and percentages. Chi-square test was used for comparing categorical data and testing any significant correlation between TIM3 and CEACAM1 expression and other clinicopathological variables included in the study. P value was set significant if it was less than 0.05. All analyses were done using SPSS (Statistical Package for Social Sciences software, version 18, Chicago, IL, USA) release 15 for Microsoft Windows (2006).

#### 3. Results:

The present study revealed significant relations between TIM-3 expression by cancer cells and tumor necrosis (P=0.043) and TIM-3 expression by TILs (P<0.001). In addition, TIM-3 expression by TILs significantly related

to TIM-3 expression by endothelial cells (P=0.009). Moreover, endothelial CEACAM-1 positivity significantly correlated to tumor grade (P<0.001), associated inflammation (P=0.030), tumor necrosis (P=0.024), muscle invasion (P=0.001) and tumor differentiation (P<0.001) as being less frequently associated with papillary differentiation. Furthermore, CEACAM-1 expression by TILs was significantly related to its expression in tumor cells (P=0.021) and to absent vascular emboli (P=0.030).

Regarding correlations between the both studied markers, expression of TIM-3 by cancer cells was significantly correlated to CEACAM-1 expression by both TILs (P=0.022) and endothelial cells (P=0.029). In addition, TIM-3 expression by TILs showed significant relation with CEACAM-1 expression by TILs (P<0.001).

Finally, no significant relations found between different TIM-3 and CEACAM-1 expressions and age, sex, tumor size, bilharziasis, perineural invasions, tumor stage and lymph node metastasis.

Parameters	CEACAM-1 expression by tumor cells					TIM-3 expression by tumor cells			
	Total (60) N	Negative/weak (6) N %	Moderate (12) N %	Strong (42) N %	<i>P</i> -value	Low (25) N %	High (35) N %	<i>P</i> -value	
Age	25		6 (249/)	15 (600/)	0.007	14 (550/)	11 (440/)	0.757	
< 65 ≥ 65	25 35	4 (16%)	6 (24%) 6 (17.1%)	15 (60%) 27 (77.1%)	0.287	14 (56%) 14 (40%)	11 (44%) 21 (60%)	0.757	
200		· · ·	0 (17.17.0)	2. (		11(10/0)	21 (00/0)		
Sex		2 (5.7%)							
Male	46				0.251			0.180	
		6 (13%)	10 (21.7%)	30 (65.2%)	0.201	29 (63%)	17 (37%)	0.100	
Female	14	0 (0%)	2 (14.3%)	12 (85.7%)		6 (42.9%)	8 (57.1%)		
Tumor size									
< 3 cm	19	1 (5.3%)	1 (5.3%)	17 (89.4%)	0.075	12 (63.2%)	7 (36.8%)	0.606	
$\geq$ 3 cm	41	5 (12.2%)	11 (26.8%)	25 (61%)		23 (56.1%)	18 (43.9%)		
Tumor grade Low	10	1 (10%)	2 (20%)	7 (70%)	1	6 (60%)	4 (40%)	0.198	
High	50	5 (10%)	10 (20%)	35 (70%)	1	19 (38%)	31 (62%)	0.198	
Bilharziasis	50	5 (1070)	10 (2070)	55 (1010)		15 (5070)	51 (0270)		
Absent	39	4 (10.3%)	6 (15.4%)	29 (74.4%)	0.473	17 (43.6%)	22 (56.4%)	0.681	
Present	21	2 (9.5%)	6 (28.6%)	13 (61.9%)		8 (38.1%)	13 (61.9%)		
Inflammation									
Mild	21	3 (14.3%)	4 (19%)	14 (66.7%)	0.939	10 (47.6%)	11 (52.4%)		
Moderate Marked	23 16	2 (8.7%) 1 (6.3%)	5 (21.7%) 3 (18.8%)	16 (69.6%) 12 (75.0%)		11 (47.8%) 4 (25.0%)	12 (52.2%)		
Marked	10	1 (0.5%)	5 (18.8%)	12 (73.0%)		4 (23.0%)	12 (75%)	0.287	
Tumor necrosis									
Absent	34	3 (8.8%)	6 (17.6%)	25 (73.5%)	0.798	18 (52.9%)	16 (47.1%)	0.043*	
Present	26	3 (11.5%)	6 (23.1%)	17 (65.4%)		7 (26.9%)	19 (73.1%)		
Vascular emboli Absent	46	5 (10.9%)	9 (19.6%)	32 (69.6%)	0.917	18 (39.1%)	28 (60.9%)	0.470	
Present	40	1 (7.1%)	3 (21.4%)	32 (09.0%) 10 (71.4%)	0.917	7 (50%)	28 (00.9%) 7 (50%)	0.470	
Perineural invasion		1 (7.170)	2 (21.170)	10 (/1.1/0)		(3070)	, (50,0)		
Absent									
Present	46	5 (10.9%)	9 (19.6%)	32 (69.6%)	0.917	20 (43.5%)	26 (56.5%)	0.606	
	14	1 (7.1%)	3 (21.4%)	10 (71.4%)		5 (35.7%)	9 (64.3%)		

# Table 1: Correlations between TIM-3 and CECAM-1 expression in tumor cells and some clinicopathological findings

Parameters			TIM-3 expressio		CEACAM-1 expression by TILs				
	Total (60) N	Negative (4) N %	Low (18) N %	High (38) N %	<i>P</i> -value	Negative (2) N %	Low (16) N %	High (42) N %	<i>P</i> -value
Age									
< 65	25	1 (4%)		16 (64%)	0.772		8 (32%)	16 (64%)	0.693
≥65	35	3 (8.6%)	8 (32%)	22 (62.9%)		1 (4%)	8 (22.9%)	26 (74.3%)	
			10 (28.6%)			1 (2.9%)			
Sex									
Male	46	3 (6.5%)	13 (28.3%)	30 (65.2%)	0.854	2 (4.3%)	11 (23.9%)	33 (71.7%)	0.534
Female	14	1 (7.1%)	· · /	. ,		· /	· · · ·	· · /	
			5 (35.7%)	8 (57.1%)		0 (0%)	5 (35.7%)	9 (64.3%)	
Tumor size									
< 3 cm	19	1(5.3%)	4 (21.1%)	14 (73.7%)	0.523	0 (0%)	4 (21.1%)	15 (78.9%)	0.455
$\geq$ 3 cm	41	3 (7.3%)	14 (34.1%)	24 (58.5%)		2 (4.9%)	12 (29.2%)	27 (65.9%)	
Tumor grade	10	0 (00/)	4 (400/)	6 (600/)	0.542	0.00/)	4 (400/)	6 (600/)	0.504
Low	10	0 (0%)	4 (40%)	6 (60%)	0.543	0 (0%)	4 (40%)	6 (60%)	0.504
High Bilharziasis	50	4 (8%)	14 (28%)	32 (64%)		2 (4%)	12 (24%)	36 (72%)	
Absent	39	2 (5.1%)	12 (30.8%)	25 (64.1%)	0.807	2 (5.1%)	11 (28.2%)	26 (66.7%)	0.508
Present	21	2 (9.1%) 2 (9.5%)	6 (28.6%)	23 (04.1%) 13 (61.9%)	0.807	2 (5.1%) 0 (0%)	5 (23.8%)	20 (00.7%) 16 (76.2%)	0.508
Inflammation	21	2 (9.5%)	0 (28.076)	15 (01.9%)		0 (0%)	5 (25.6%)	10 (70.276)	
Mild	21	1 (4.8%)	8 (38.1%)	12 (57.1%)		1 (4.8%)	8 (38.1%)	12 (57.1%)	
Moderate	23	3 (13%)	7 (30.4%)	13 (56.5%)	0.306	1 (4.3%)	7 (30.4%)	15 (65.2%)	
Marked	16	0 (0%)	3 (18.8%)	13 (81.3%)	0.500	0 (0%)	1 (6.3%)	15 (93.8%)	0.100
Tumor necrosis		0(0/0)	5 (10.070)	15 (01.570)		0 (0/0)	1 (0.570)	10 (10.070)	0.182
Absent	34	2 (5.9%)	10 (29.4%)	22 (64.7%)	0.949	0 (0%)	9 (26.5%)	25 (73.5%)	0.252
Present	26	2 (3.9%) 2 (7.7%)	8 (30.8%)	22 (04.7%) 16 (61.5%)	0.949	2 (7.7%)	9 (20.5%) 7 (26.9%)	23 (75.5%) 17 (65.4%)	0.232
Vascular emboli	20	2 (1.170)	8 (50.870)	10 (01.570)		2(1.170)	7 (20.970)	17 (05.470)	
Absent	46	2 (4.3%)	13 (28.3%)	31 (67.4%)	0.316	0 (0%)	12 (26.1%)	34 (73.9%)	0.030*
Present	14	2 (14.3%)	5 (35.7%)	7 (50%)	0.510	2 (14.3%)	4 (28.6%)	8 (57.1%)	0.000
Perineural invasion		- (- 17.0)	5 (55.779)	, (20/0)		2 (11.270)	1 (20.070)	0 (07.170)	
Absent	46	2 (4.3%)	12 (26.1%)	32 (69.6%)	0.149	1 (2.2%)	11 (23.9%)	34 (73.9%)	0.409
Present	14	2 (14.2%)	6 (42.9%)	6 (42.9%)		1 (7.1%)	5 (35.7%)	8 (57.1%)	5.102

# Table 2: Correlations between TIM-3 and CECAM-1 expression in TILs and some clinicopathological findings

Parameters		TIM-3 expression by	v endothelial cells		CEACAM-1 expression by endothelial cells			
	Total (60) N	Negative (5) N %	Positive (55) N %	<i>P</i> -value	Negative (6) N %	Positive (54) N %	<i>P</i> -value	
Age								
< 65	25	1 (4%)		0.305		22 (88%)	0.663	
≥65	35	4 (11.4%)	24 (96%)		3 (12%)	32 (91.4%)		
			31 (88.6%)		3 (8.6%)			
Sex								
Male	46	5 (10.9%)	41 (89.1%)	0.198	4 (8.7%)	42 (91.3%)	0.542	
Female	14	0 (0%)	14 (100%)		· · /	10 (05 70/)		
Tumor size					2 (14.3%)	12 (85.7%)		
< 3 cm	19	3 (15.8%)	16 (84.2%)	0.155	2 (10.5%)	17 (89.5%)	0.926	
≥3 cm	41	2 (4.9%)	39 (95.1%)	0.155	4 (9.8%)	37 (90.2%)	0.920	
Tumor grade	71	2 (4.970)	55 (55.170)		+ (3.670)	57 (50.270)		
Low	10	1 (10%)	9 (90%)	0.835	6 (60%)	4 (40%)	0.000*	
High	50	4 (8%)	46 (92%)		0 (0%)	50 (100%)		
Bilharziasis					· · /	· /		
Absent	39	2 (5.1%)	37 (94.9%)	0.221	5 (12.8%)	34 (87.2%)	0.321	
Present	21	3 (14.3%)	18 (85.7%)		1 (4.8%)	20 (95.2%)		
Inflammation								
Mild	21	1 (4.8%)	20 (95.2%)		5 (23.8%)	16 (76.2%)		
Moderate	23	2 (8.7%)	21 (91.3%)	0.698	1 (4.3%)	22 (95.7%)		
Marked	16	2 (12.5%)	14 (87.5%)		0 (0%)	16 (100%)	0.030*	
Tumor necrosis								
Absent	34	4 (11.8%)	30 (88.2%)	0.271	6 (17.6%)	28 (82.4%)	0.024*	
Present	26	1 (3.8%)	25 (96.2%)		0 (0%)	26 (100%)		
Vascular emboli								
Absent	46	5 (10.9%)	41 (89.1%)	0.198	6 (13.0%)	40 (87.0%)	0.154	
Present	14	0 (0%)	14 (100%)		0 (0%)	14 (100%)		
Perineural invasion								
Absent	46	4 (8.7%)	42 (91.3%)	0.854		40 (87.0%)		
Present	14	1 (7.1%)	13 (92.9%)		6 (13.0%) 0 (0%)	14 (100%)	0.154	

#### Table 3: Correlations between TIM-3 and CECAM-1 expression in endothelial cells and some

#### clinicopathological findings



Chart 1: Correlations between histological subtypes and CEACAM-1 expression by endothelial cells

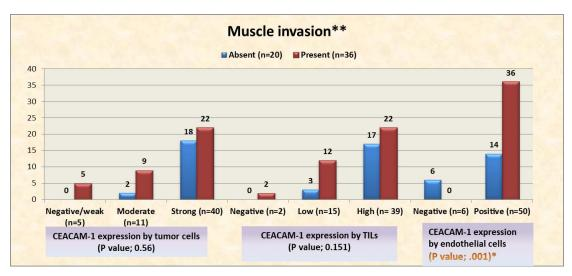

\*\*56 cases as 4 cases were excluded from correlations as they did not have submitted

muscularis propria.

Chart 2: Correlations between muscle invasion and CEACAM-1 expressions

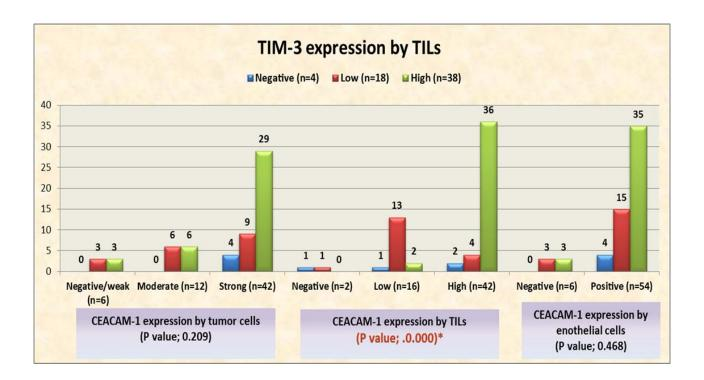

## Chart 3: Correlations between TIM-3 expression by TILs and different expressions of CEACAM-1

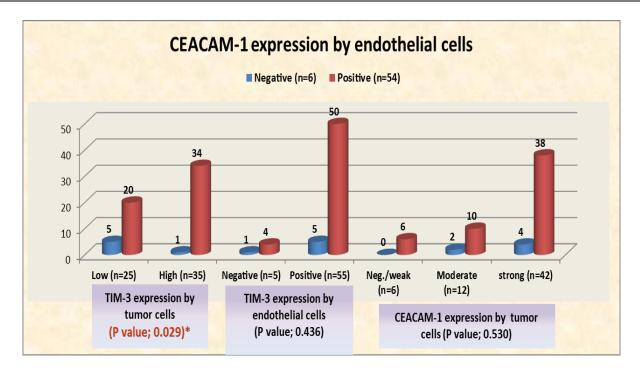

Chart 4: Correlations between CEACAM-1 expression by endothelial cells and other different expressions of TIM-3 and CEACAM-1

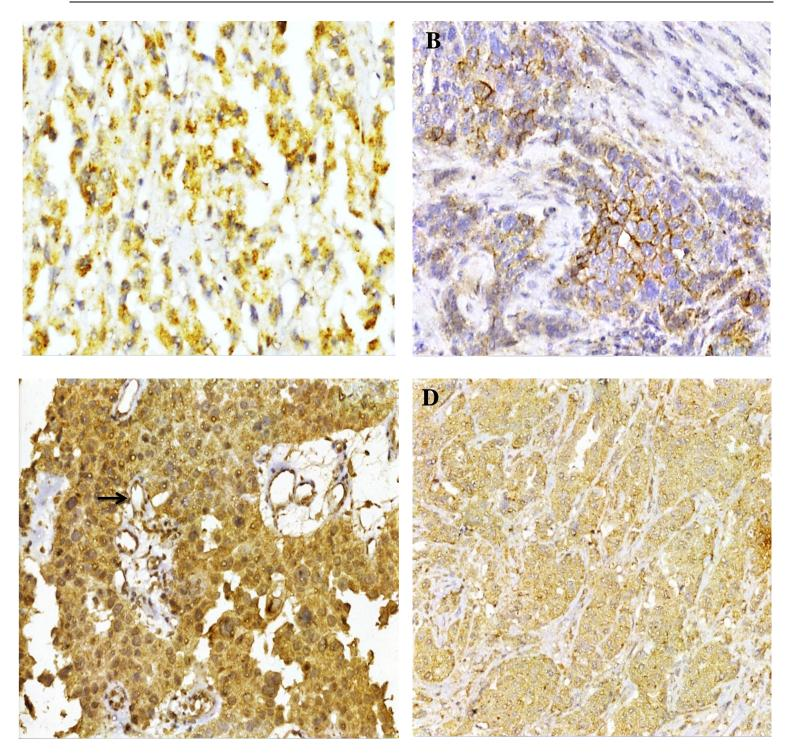

**Figure (1)**: Immunohistochemical expression of TIM-3. **A**: Positive cytoplasmic expression in UC cells (original magnification (OM); x40). **B**: Positive membranous expression in UC cells (OM; x40). **C**: strong cytoplasmic TIM-3 staining intensity in UC cells, as well as TIM-3 expression by endothelial cells (arrow) (OM; x20). **D**: Intermediate cytoplasmic TIM-3 staining intensity in UC cells (OM; x20).

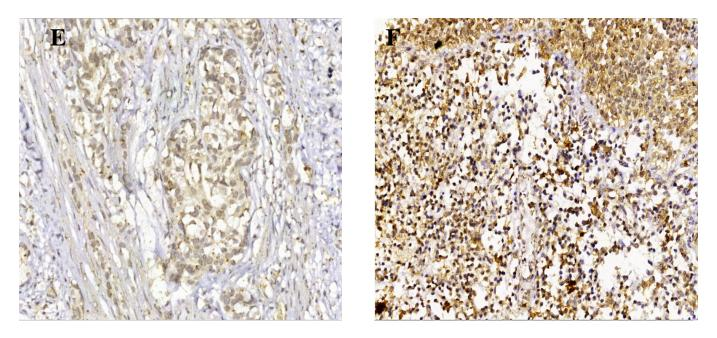

(Figure 1; continued): E: Negative/weak cytoplasmic TIM-3 staining intensity in UC cells (OM; x20).F: TIM-3 positive tumor infiltrating mononuclear cells (OM; x20).

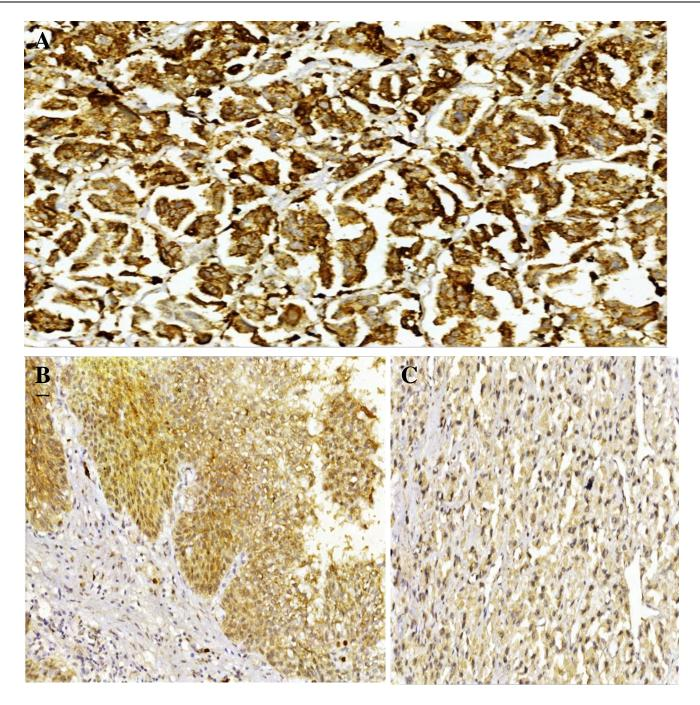

**Figure (2)**: Immunohistochemical expression of CEACAM-1 in UC cells. **A**: Strong cytoplasmic & membranous CEACAM-1 staining intensity (OM; x20). **B**: Intermediate cytoplasmic CEACAM-1 staining intensity (OM; x10). **C**: Weak cytoplasmic CEACAM-1 staining intensity (OM; x10).

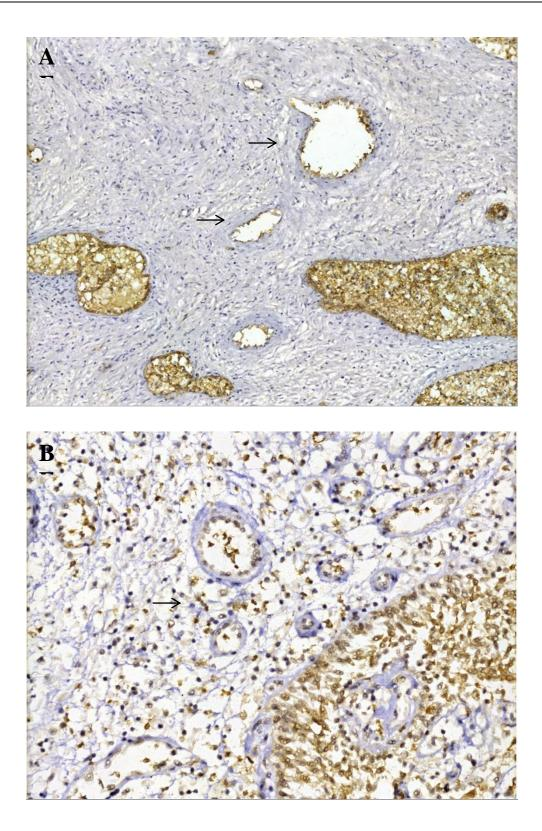

**Figure (3):** Invasive high grade urothelial carcinoma **A**: showing positive cytoplasmic CEACAM-1 expression, as well as CEACAM-1 expression by endothelial cells (arrow) (OM; x10). **B**: CEACAM-1 positive tumor infiltrating mononuclear cells (arrow) (OM; x20).

#### 4. Discussion:

Bladder cancer ranks the 9<sup>th</sup> most frequently diagnosed cancer in the world, and the 13<sup>th</sup> in terms of deaths (16). Immune checkpoint inhibition is one of the most exciting and promising areas of research in cancer therapeutics. Targeting TIM-3 might be a promising approach for cancer immunotherapy. А recent study have highlighted that TIM-3 has an important role to play in T-cell exhaustion and correlates with the outcome of anti-PD-1 therapy (17).

The co-expression of CEACAM-1 is required for TIM-3 glycosylation and protein stability, and the inhibitory function of TIM-3 is compromised in the absence of CEACAMlexpression (**18**).

From this point of view, this research was concerned with studying the expression of both TIM-3 and CEACAM-1 in urothelial carcinoma of the urinary bladder in a group of Egyptian patients aiming that both of them could be target molecules in urothelial carcinoma therapy.

In accordance with Yang et al., 2015 who were the first to report TIM-3 expression in bladder urothelial carcinoma (6), the present study revealed that immunohistochemical TIM-3 expression was detected in bladder cancer cells (100% of cases), TILs (93% of cases) and endothelial cells (91.7% of cases).

The high expression of TIM-3 by tumor cells in this study was more frequently associated with tumor necrosis. This could be explained by that TIM-3 expression in malignant cells may represent one of the various mechanisms used by the tumor cells to escape immune surveillance facilitating their onset, rapid growth and dissemination. As known, rapidly growing malignant tumors frequently encounter hypoxia and nutrient deprivation resulting in necrotic cell death in the core region of solid tumors.

It has been reported that the expression levels of TIM-3 were significantly correlated with advanced pathological grade and T stage (6). Furthermore, a recent meta-analysis study concluded that TIM-3 expressions on tumor cells were significantly associated with poor overall survival in most solid cancers in human and related positively with nodal metastasis, tumor grade and PD-1 expression (19).

Our study revealed that high TIM-3 expression by tumor cells was more frequently associated with higher tumor grade, stage and nodal metastasis but these relations were statistically insignificant. This may be due to small sample size of both low grade tumors and radical cystectomy specimens in our study.

In line with our study, TIM-3 expressions in tumor cells have also been reported in several human malignancies including melanoma, gastric cancer, lung cancer, cervical cancer, and prostate cancer indicating that TIM-3 may not only suppress anti-tumor immunity, but also directly promote cancer progress (20).

In this study, TIM-3 expression by TILs was high in 63.3% of cases and showed significant correlation with TIM-3 expression by tumor cells indicating that TIM-3 may play a key role in the bladder UC related immune suppression. It has been shown that TIM-3 expression is elevated on circulating or tumorinfiltrating T cells from patients with other various tumors, and is associated with progression and poor prognosis (**21**). Several studies also confirmed that TIM-3 expression in TILs is associated with severe T cell dysfunction in several types of cancers including renal cell carcinoma, gastric cancer, and NSCLC (**5**).

In bladder cancer patients Zhang et al 2018 reported increased TIM-3 expression in NK cells with reduced cytotoxicity and TIM-3 blockade has allowed the NK cells to acquire higher cytotoxicity (**22**). Another study has demonstrated that there was a trend toward a higher expression of TIM-3 in NK cells, CD4+ and CD8+ T cells in patients who were refractory to BCG compared to responders, suggesting a possible role in the disease aggressiveness (**23**).

Regarding which is better, with unexplained mechanism TIM-3 expression on tumor cells has been reported to have greater prognostic value than its expression on TILs despite being mainly expressed on immune cells with lower expression in tumor cells (19).

In the present study, TIM-3 expression by endothelial cells positively correlated with TIM-3 expression on TILs. Endothelial TIM-3 expression was also reported in melanoma (24), B-cell lymphoma (25) and osteosarcoma (26) promoting their growth and metastasis.

Regarding CEACAM-1 expression, it was noted in 90% of the studied cases within cancer cells and endothelial cells. The endothelial expression was significantly related to tumor grade and muscle invasive group. Similarly, Oliveira-Ferrer et al., 2004 reported that all cases with invasive bladder tumors showed CEACAM-1-positive blood vessels in close association with the tumor cell groups. However, they stated that CEACAM-1 expression appears to be downregulated in bladder cancer cells, while concurrently upregulated in endothelial cells of tumoral adjacent blood vessels (27).

This conflict regarding CEACAM-1 expression by cancer cells whether up or downregulated could be explained by the fact that CEACAM-1 has many isoforms as well as the different antibody clones used and different staining conditions. Indeed, many results have demonstrated an isoform-specific functionality of CEACAM-1, thus increasing the complexity of this system (**28**).

Our study revealed that CEACAM-1 endothelial expression was significantly

related to presence of tumor necrosis and increased associated inflammation. It has been recognized that inflammation and necrosis promote tumor growth; and the inflammatory pathways are important for angiogenesis, stromagenesis and epithelial proliferation promotion (29). In addition, endothelial is CEACAM-1 expression believed to stimulate vascular endothelial growth factor fibroblast growth factor dependent and proangiogenic activities and thus, promoting angiogenesis (30).

Furthermore, our study revealed high significant relations between tumor subtypes and expression of CEACAM-1 by endothelial cells as all negative cases (n=6) were of papillary differentiation. This could be explained by that our all studied cases with papillary differentiation were non-muscle invasive. Thus, from our above significant correlations of endothelial CEACAM-1 expression, the latter could be a marker of tumor progression and invasiveness.

However, no significant correlation has been found in our study between endothelial CEACAM-1 expression and lymphovascular invasion. This could be explained by the fact that CEACAM-1 has another function in endothelial cells besides promoting angiogenesis which is regulation of vascular integrity and permeability (**31**).

Our study showed that CEACAM-1 expression appeared in 96% of cases within

TILs. Many studies have demonstrated that CEACAM-1 expressed on the surface of effector immune cells is considered to be a crucial molecule in the down-regulation of and inhibit immune responses may cytotoxicity and attenuate antitumor immunity in natural killer cells. Moreover, antitumor effects have been enhanced by using monoclonal antibodies to block the inhibitory CEACAM-1 pathway in malignant melanoma and lung cancer (32).

Also, significant positive correlation was found between CEACAM-1 expression by both TILs and tumor cells. Keeping with our findings, many studies have demonstrated that homophilic interactions of CEACAM-1, occurring between CEACAM-1 positive TILs and CEACAM-1 positive tumor cells, may inhibit multiple effector functions of TILs thus protecting tumor cells from immune attacks (**33, 34, 35**). Similar findings have been reported in gliomas (**32**). Thus, CEACAM1 may be a promising target candidate for urothelial carcinoma immunotherapies.

An apparently paradox finding in the present study is that the high expression of CEACAM-1 in TILs was more frequently associated with absent vascular emboli. It worth mentioning that CEACAM-1 can function as a tumor suppressor as CEACAM1-L isoforms can transduce inhibitory signals (**36**). Indeed, CEACAM-1 works together with specific signaling factors, proteins and receptors, dependent on the various contexts in which it occurs, therefore, its role should be interpreted separately in each of these different cell types, tissues and pathological conditions (**30**).

In this study, CEACAM-1 expression in TILs was significantly positively correlated with TIM-3 expression in both TILs and tumor cells. Also, positive CEACAM-1 endothelial cell expression was more frequently associated with high TIM-3 expression by tumor cells (P value: 0.029). mentioned As before. CEACAM-1 serves as a heterophilic ligand for TIM-3 which is required for its ability to mediate T-cell exhaustion, and this interaction is crucial in regulating anti-tumor immunity (7). In colon cancer, Zhang et al., 2017 have reported that co-expression of TIM-3 and CEACAM1 on TILs can promote T cell exhaustion (9).

However, a recent study has demonstrated that CEACAM1 inhibits T cell activation, but without any evidence that this receptor has a role in TIM-3 function. Also, co-transfection experiments in that study did not indicate that CEACAM1 promotes surface expression of TIM-3 (**37**).

#### 5. Conclusion and Recommendations:

The high co-expression of CEACAM-1 and TIM-3 in TILs may play a key role in the bladder urothelial carcinoma related immune suppression. Moreover, the multiple significant correlations found between different TIM-3 expressions and CEACAM-1 expressions support the data describing the latter as heterophilic ligand for the former. In addition, the aberrant expression of TIM-3 within tumor cells and its relation to necrosis may indicate a role for TIM-3 in urothelial cancer development. Added to that. endothelial CEACAM-1 expression could be a marker of tumor progression and invasiveness as it was expressed in muscle invasive urothelial cancers and absent in non-muscle invasive caners with papillary differentiation and in most low grade tumors in this study.

New treatment targeting TIM-3 and CEACAM-1 could offer a breakthrough in cancer treatment and improve patient outcomes. Future studies with larger sample sizes are recommended to more explore the function of TIM-3 and CEACAM-1 and other immune checkpoint inhibitors in bladder urothelial carcinoma that could be a promising immunotherapeutic targets.

#### 6. References:

- Kim, T. J., Cho, K. S., & Koo, K. C. (2020). Current Status and Future Perspectives of Immunotherapy for Locally Advanced or Metastatic Urothelial Carcinoma: A Comprehensive Review. *Cancers*, 12(1), 192.
- Wagih, M., & Kamel, M. (2020). Evaluation of androgen receptor status in

urothelial carcinoma of the urinary bladder in Egyptian patients: an immunohistochemical study. *African Journal of Urology*, 26(1), 1-5.

- Tripathi, A., & Plimack, E. R. (2018). Immunotherapy for urothelial carcinoma: current evidence and future directions. *Current urology reports*, 19(12), 109.
- Li, H., Zhang, Q., Shuman, L., Kaag, M., Raman, J. D., Merrill, S., ... & Chen, G. (2020). Evaluation of PD-L1 and other immune markers in bladder urothelial carcinoma stratified by histologic variants and molecular subtypes. *Scientific reports*, 10(1), 1-9.
- Kim, H. D., & Park, S. H. (2019). Immunological and clinical implications of immune checkpoint blockade in human cancer. *Archives of pharmacal research*, 1-15.
- Yang, M., Yu, Q., Liu, J., Fu, W., Cao, Y., Yu, L., ... & Wang, Y. (2015). T-cell immunoglobulin mucin-3 expression in bladder urothelial carcinoma: Clinicopathologic correlations and association with survival. *Journal of surgical oncology*, *112*(4), 430-435.
- Huang, Y. H., Zhu, C., Kondo, Y., Anderson, A. C., Gandhi, A., Russell, A., ... & Clayton, K. L. (2016). CEACAM1 regulates TIM-3-mediated tolerance and

exhaustion (vol 517, pg 386, 2015). *Nature*, *536*(7616), 359-359.

- Tilki, D., Singer, B. B., Shariat, S. F., Behrend, A., Fernando, M., Irmak, S., ... & Ergün, S. (2010). CEACAM1: a novel urinary marker for bladder cancer detection. *European urology*, 57(4), 648-654.
- Zhang, Y., Cai, P., Li, L., Shi, L., Chang, P., Liang, T., ... & Hu, L. (2017). Coexpression of TIM-3 and CEACAM1 promotes T cell exhaustion in colorectal cancer patients. *International immunopharmacology*, 43, 210-218.
- 10.Wolf, Y., Anderson, A. C., & Kuchroo, V.
  K. (2019). TIM3 comes of age as an inhibitory receptor. *Nature Reviews Immunology*, 1-13.
- Moch, H., Cubilla, A. L., Humphrey, P. A., Reuter, V. E., & Ulbright, T. M. (2016). The 2016 WHO classification of tumours of the urinary system and male genital organs—part A: renal, penile, and testicular tumours. *European urology*, 70(1), 93-105.
- 12.Bochner, B.H., Hansel, D.E., Efstathiou, J.A., Konety, B., Lee, C.T., Mckiernan, J.M., Plimack, E.R., Reuter, V.E., Sridhar, S., Vikram, R., Stadler, W. M. (2017).
  AJCC Cáncer Staging Manual. In M. B. Amin (Ed.), *AJCC Cancer Staging Manual* (8th ed., p. 758, 759, 760, 763,764). Springer.

- 13.Shan, B., Man, H., Liu, J., Wang, L., Zhu, T., Ma, M., ... & Li, P. (2016). TIM-3 promotes the metastasis of esophageal squamous cell carcinoma by targeting epithelial-mesenchymal transition via the Akt/GSK-3β/Snail signaling pathway. *Oncology reports*, 36(3), 1551-1561.
- 14.Holland, B. C., Sood, A., Delfino, K., Dynda, D. I., Ran, S., Freed, N., & Alanee, S. (2019). Age and sex have no impact on expression levels of markers of immune cell infiltration and immune checkpoint pathways in patients with muscle-invasive urothelial carcinoma of the bladder treated with radical cystectomy. *Cancer Immunology, Immunotherapy*, 68(6), 991-997.
- 15.Wang, N., Feng, Y., Wang, Q., Liu, S., Xiang, L., Sun, M., ... & Wei, F. (2014). Neutrophils infiltration in the tongue squamous cell carcinoma and its correlation with CEACAM1 expression on tumor cells. *PloS one*, 9(2).
- 16.Donin, N. M., Lenis, A. T., Holden, S., Drakaki, A., Pantuck, A., Belldegrun, A., & Chamie, K. (2017). Immunotherapy for the treatment of urothelial carcinoma. *The Journal of urology*, *197*(1), 14-22.
- 17.He, Y., Cao, J., Zhao, C., Li, X., Zhou, C., & Hirsch, F. R. (2018). TIM-3, a promising target for cancer immunotherapy. *OncoTargets and therapy*, *11*, 7005.

- 18.Das, M., Zhu, C., & Kuchroo, V. K. (2017). Tim-3 and its role in regulating anti-tumor immunity. Immunological reviews, 276(1), 97-111.
- 19.Qin, S., Dong, B., Yi, M., Chu, Q., & Wu,K. (2020). Prognostic values of TIM-3 expression in patients with solid tumors: a meta-analysis and databa
- 20.Xu, Y., Jiang, X., & Huang, Y. (2017). Tcell immunoglobulin and mucin-domain containing-3 in malignant cancers. *Translational Cancer Research*, 6(3), 613-619.
- 21.Li, J., Liu, X., Duan, Y., Liu, Y., Wang, H., Lian, S., Zhuang, G., & Fan, Y. (2017). Combined Blockade of Т Cell Immunoglobulin and Mucin Domain 3 and Carcinoembryonic Antigen-Related Cell Adhesion Molecule 1 Results in Durable Therapeutic Efficacy in Mice with Gliomas. Medical Intracranial science monitor : international medical journal of experimental and clinical research, 23, 3593-3602.
- 22.Zhang, W., Feng, H., Chen, Q., Lu, X., & Ge, J. (2018). The functional potency of natural killer cells in response to IL-2/IL-15/IL-21 stimulation is limited by a concurrent upregulation of Tim-3 in bladder cancer. *Experimental cell research*, 372(2), 92-98.

- 23.Audenet, F., Farkas, A. M., Anastos, H., Galsky, M. D., Bhardwaj, N., & Sfakianos, J. P. (2018). Immune phenotype of peripheral blood mononuclear cells in patients with high-risk non-muscle invasive bladder cancer. *World journal of urology*, 36(11), 1741-1748.
- 24.Wu, F. H., Yuan, Y., Li, D., Lei, Z., Song,
  C. W., Liu, Y. Y., ... & Zhang, G. M. (2010). Endothelial cell-expressed Tim-3 facilitates metastasis of melanoma cells by activating the NF-κB pathway. *Oncology reports*, 24(3), 693-699.
- 25.Huang, X., Bai, X., Cao, Y., Wu, J., Huang, M., Tang, D., ... & Zhou, X. (2010). Lymphoma endothelium preferentially expresses Tim-3 and facilitates the progression of lymphoma by mediating immune evasion. *Journal of Experimental Medicine*, 207(3), 505-520.
- 26.Shang, Y., Li, Z., Li, H., Xia, H., & Lin, Z. (2013). TIM-3 expression in human osteosarcoma: Correlation with the expression of epithelial-mesenchymal transition-specific biomarkers. *Oncology letters*, 6(2), 490-494.
- 27.Oliveira-Ferrer, L., Tilki, D., Ziegeler, G., Hauschild, J., Loges, S., Irmak, S., ... & Ergün, S. (2004). Dual role of carcinoembryonic antigen-related cell adhesion molecule 1 in angiogenesis and

invasion of human urinary bladder cancer. *Cancer research*, 64(24), 8932-8938.

- 28.Oliveira-Ferrer, L., Goswami, R., Galatenko, V., Ding, Y., Eylmann, K., Legler, K., ... & Milde-Langosch, K. (2018). Prognostic impact of CEACAM1 in node-negative ovarian cancer patients. *Disease markers*, 2018.
- 29.Richards, C. H., Roxburgh, C. S. D., Anderson, J. H., McKee, R. F., Foulis, A. K., Horgan, P. G., & McMillan, D. C. (2012). Prognostic value of tumour necrosis and host inflammatory responses in colorectal cancer. *British journal of surgery*, 99(2), 287-294.
- 30.Calinescu, A., Turcu, G., Nedelcu, R. I., Brinzea, A., Hodorogea, A., Antohe, M., ... & Ion, D. A. (2018). On the dual role of carcinoembryonic antigen-related cell adhesion molecule 1 (CEACAM1) in human malignancies. *Journal of immunology research*, 2018.
- 31.Beauchemin, N., & Arabzadeh, A. (2013). Carcinoembryonic antigen-related cell adhesion molecules (CEACAMs) in cancer progression and metastasis. *Cancer and Metastasis Reviews*, 32(3-4), 643-671.
- 32.Li, J., Liu, X., Duan, Y., Wang, H., Su, W., Wang, Y., ... & Fan, Y. (2018). Abnormal expression of circulating and tumorinfiltrating carcinoembryonic antigenrelated cell adhesion molecule 1 in patients

with glioma. *Oncology letters*, 15(3), 3496-3503.

- 33.Gray-Owen, S. D., & Blumberg, R. S. (2006). CEACAM1: contact-dependent control of immunity. *Nature Reviews Immunology*, 6(6), 433.
- 34.Markel, G., Seidman, R., Stern, N., Cohen-Sinai, T., Izhaki, O., Katz, G., ... & Mandelboim, O. (2006). Inhibition of human tumor-infiltrating lymphocyte effector functions by the homophilic carcinoembryonic cell adhesion molecule 1 interactions. *The Journal of Immunology*, 177(9), 6062-6071.
- 35.Li, Y., & Shively, J. E. (2013). CEACAM1 regulates Fas-mediated apoptosis in Jurkat T-cells via its interaction with β-catenin. Experimental Cell Research, 319(8), 1061–1072.
- 36.Ueshima, C., Kataoka, T. R., Takei, Y., Hirata, M., Sugimoto, A., Hirokawa, M., ... & Haga, H. (2017). CEACAM 1 long isoform has opposite effects on the growth of human mastocytosis and medullary thyroid carcinoma cells. *Cancer medicine*, 6(4), 845-856.
- 37.Linhares, A. D. S., Kellner, F., Jutz, S., Zlabinger, G. J., Gabius, H. J., Huppa, J. B., ... & Steinberger, P. (2020). TIM-3 and CEACAM1 do not interact in cis and in trans. *European Journal of Immunology*.